

4.11.6. Retina & Retinal pigment Epithelium (VI): Retinal Vascular Occlusions

Central retinal vein occlusion

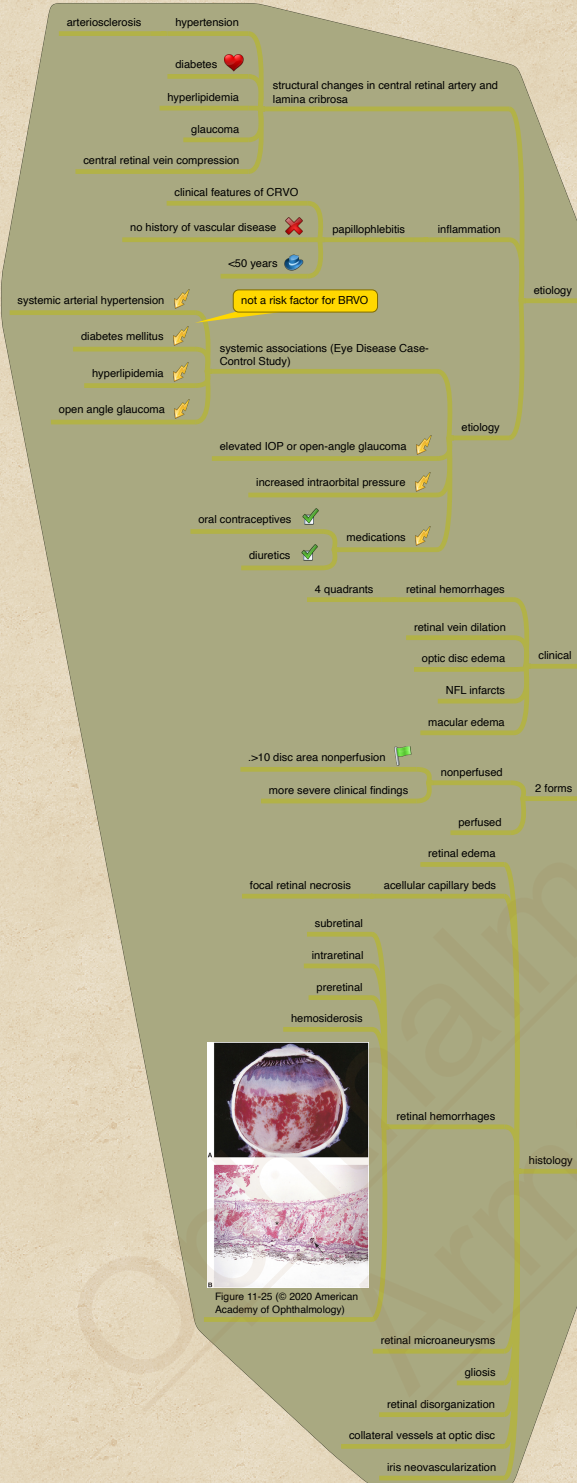

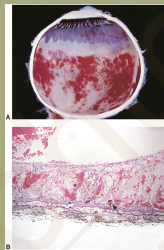

Figure 11-25 (© 2020 American Academy of Ophthalmology)

Central retinal artery occlusion

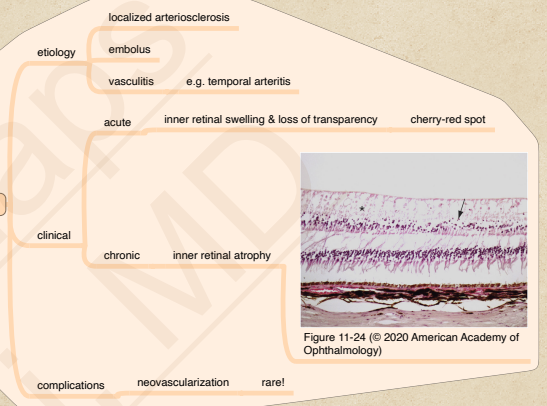

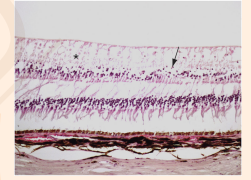

Figure 11-24 (© 2020 American Academy of Ophthalmology)

Branch retinal artery occlusion



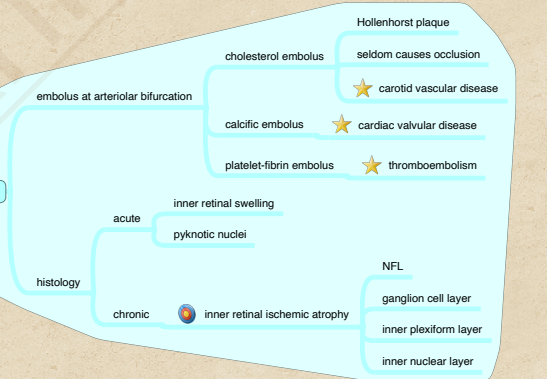

Branch retinal vein occlusion

