

**9.6.2. Anterior Uveitis (II): HLA-B27-related Diseases**

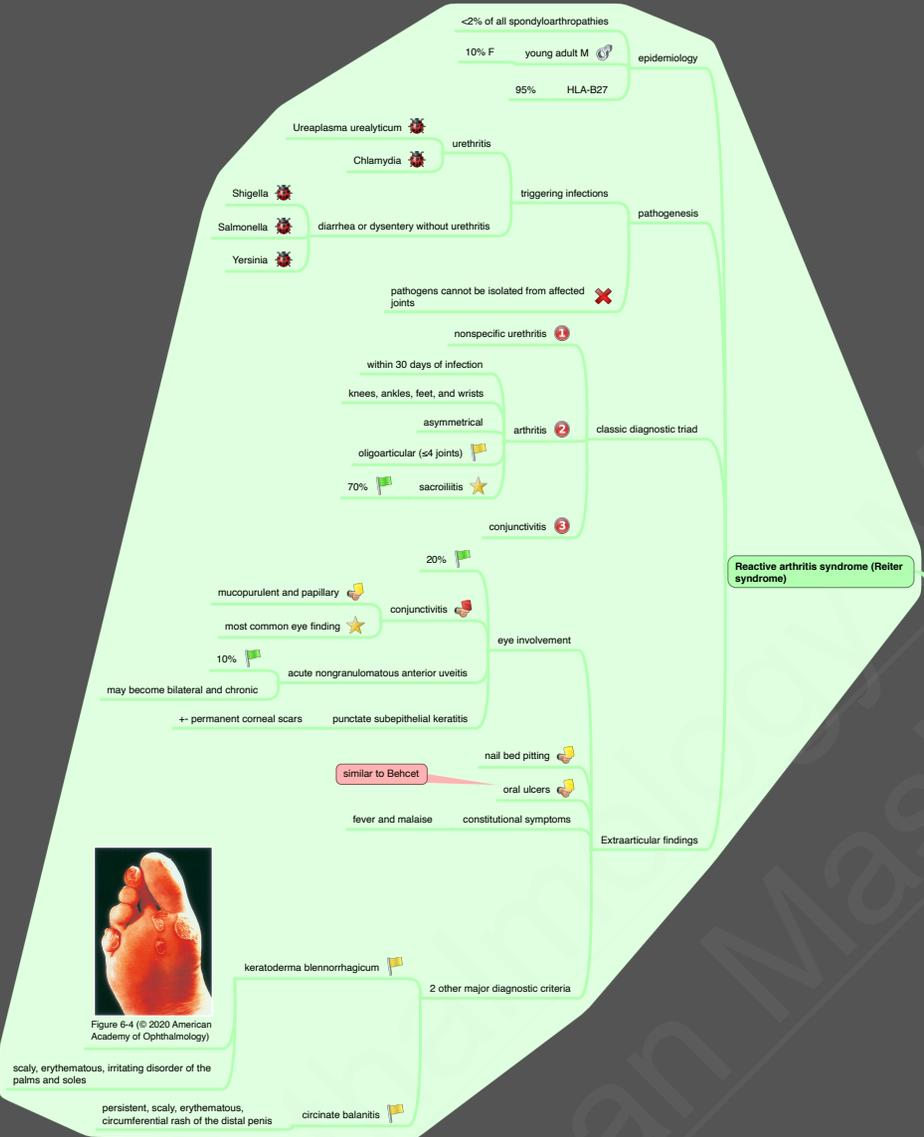

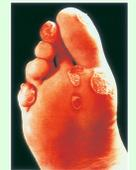

Figure 6-4 (© 2020 American Academy of Ophthalmology)

scaly, erythematous, irritating disorder of the palms and soles

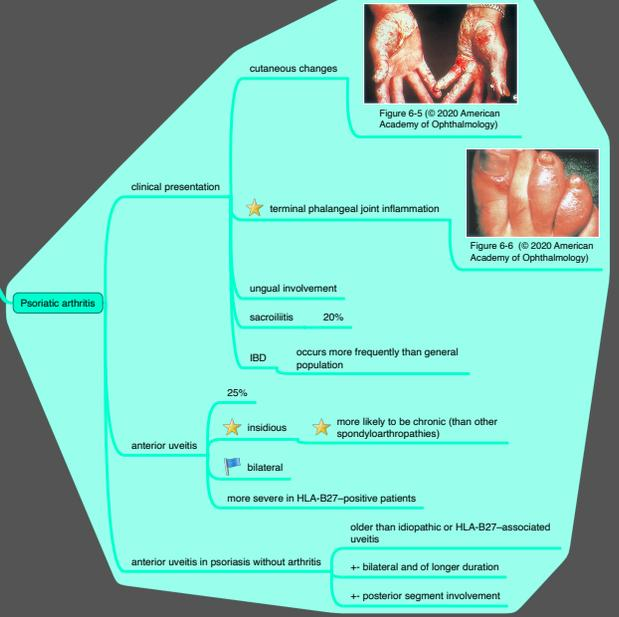

Figure 6-5 (© 2020 American Academy of Ophthalmology)



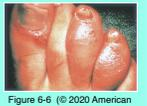

Figure 6-6 (© 2020 American Academy of Ophthalmology)

